Comparison of Suprachoroidal and Intravitreal Injection Flow Mechanics Analyzed via Multimodal Imaging

Shree Kurup, MD, FACP

Director, Division of Vitreoretinal Diseases, Surgery and Ocular Immunology and Uveitis, University Hospitals



Co-authors: Cherry Wan, PhD¹ Thomas A. Ciulla, MD, MBA¹ 1. Clearside Biomedical, Inc. American Society of Retina Specialists
39th Annual Scientific Meeting
October 8 – 12, 2021

Financial Disclosures

SK: Consultant for Allergan, Clearside, Alimera, Regeneron, I CROWD

CW: Clearside Biomedical, Employment & Shareholder

TC: Clearside Biomedical, Employment & Shareholder

Core Advantages of Treating via the Suprachoroidal Space

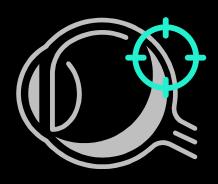



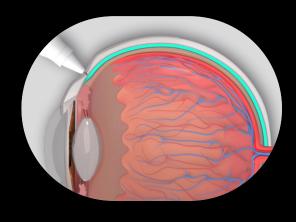

TARGETED

The back of the eye is the location of many irreversible and debilitating visual impairments¹

for efficacy

COMPARTMENTALIZED

Drug is compartmentalized in the suprachoroidal space, which helps keep it away from non-diseased tissues²

for safety

BIOAVAILABLE

Fluid spreads circumferentially and posteriorly when injected within the suprachoroidal space, bathing the choroid and adjacent areas with drug³

for durability

Suprachoroidal injection shows posterior and diffuse spread; IVT injection shows injectate bolus in vitreous

Intravitreal Injection

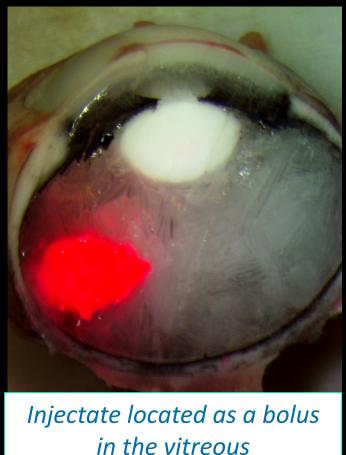

Suprachoroidal Injection

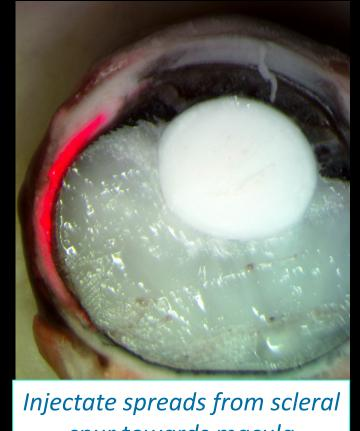

spur towards macula



Suprachoroidal injectate spreads immediately in circumferential and posterior directions

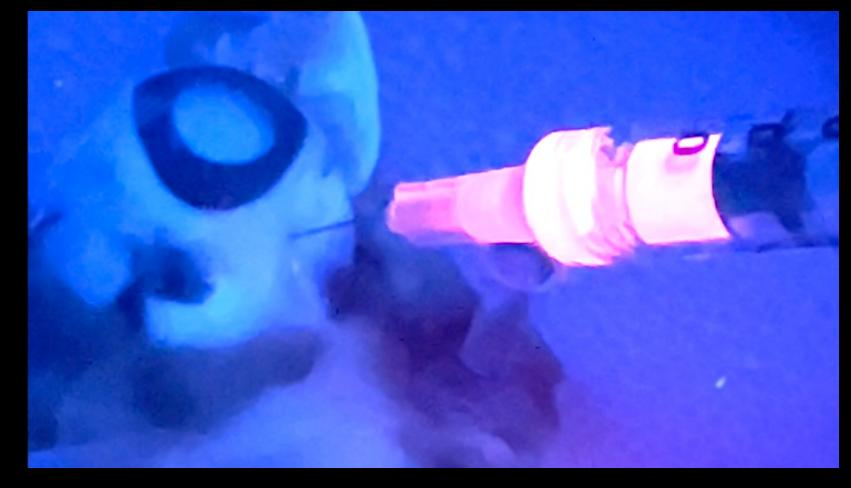

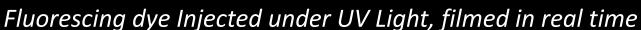

Suprachoroidal injectate spreads immediately in circumferential and posterior directions

Intravitreal Injection

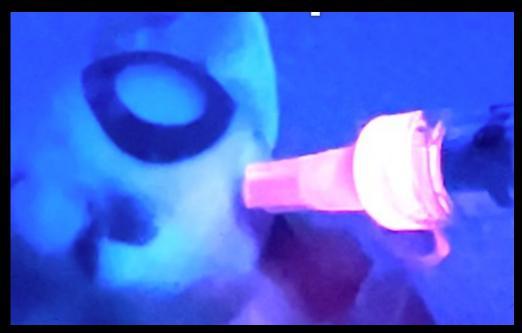

Suprachoroidal Injection

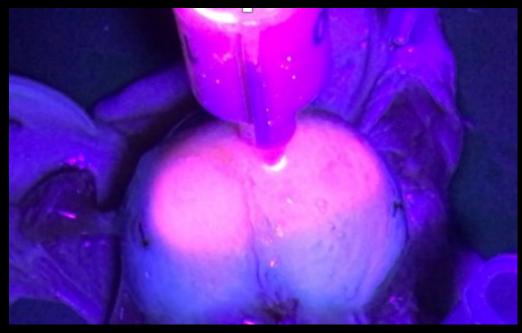



No injectate spread visible, fluorescence is muted by the overlying pigmented choroid and retinal pigment epithelium

Fluorescing particles spread immediately around the globe circumferentially and posteriorly

Endoscopic video of suprachoroidal and IVT injection to visualize injection internally

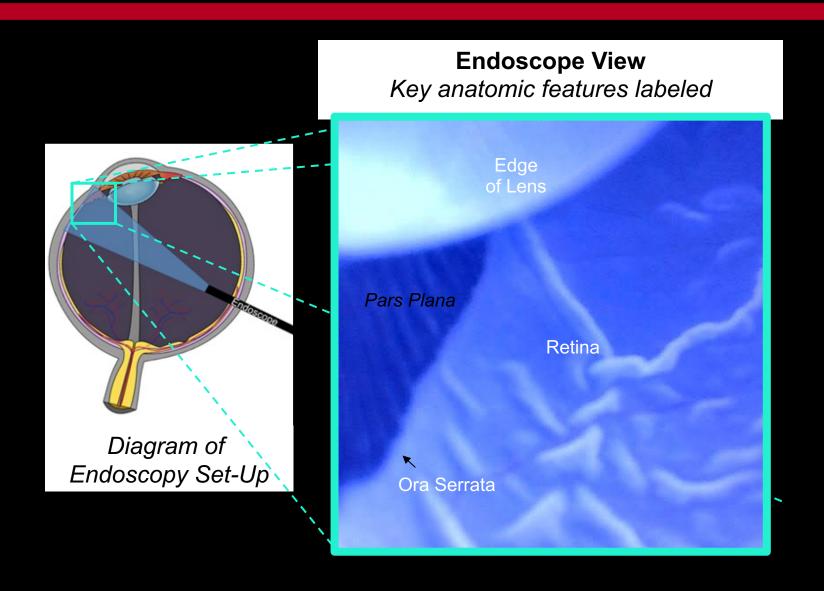

Suprachoroidal injection shows localized tissue depression, then expansion with no needle penetration through choroid & retina



Suprachoroidal injection shows localized tissue depression, then expansion with no needle penetration through choroid & retina

IVT Injection



Needle

penetration

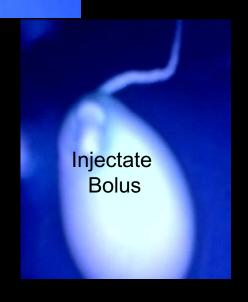

Suprachoroidal Injection





Core Advantages of Treating via the Suprachoroidal Space

Targeted Delivery

Directly to posterior tissues

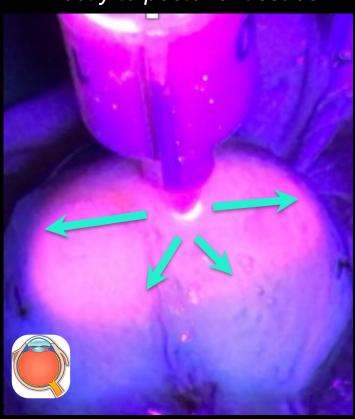

Compartmentalized

Away from non-diseased tissues

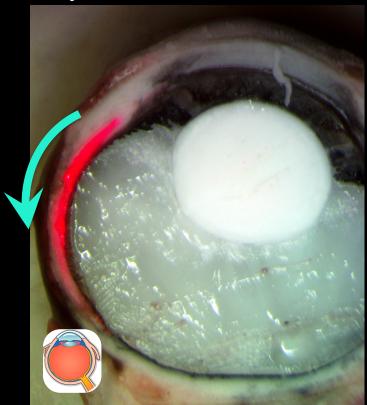

Bioavailable

Bathing choroid & adjacent tissues

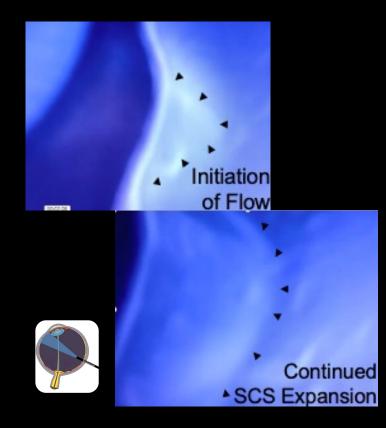

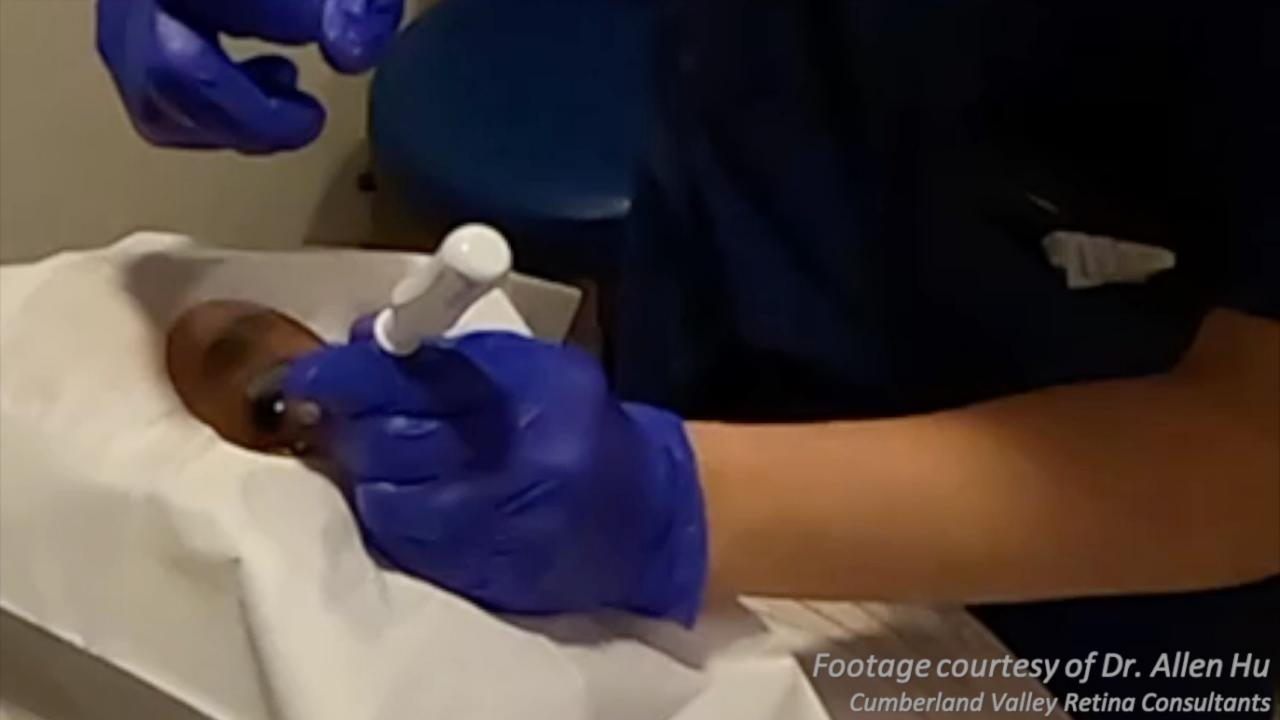

Key Takeaways

- Imaging of suprachoroidal injections demonstrates
 - acute opening of the SCS
 - circumferential, posterior spread of injectate
 - compartmentalization of injectate to posterior tissues
- These multimodal imaging methodologies support the potential of suprachoroidal injections to target affected tissue layers in chorioretinal disorders.